# **FOOT AND MOUTH DISEASE IN PIGS**

## PROGRESSION OF LESIONS

#### DAYS 2, 4, AND 6 POST-INFECTION

### DAY 2

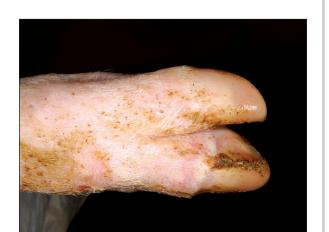

Blanched coronary band.

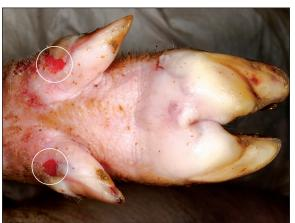

Vesicles of hoof pads and ruptured vesicles of dewclaws.

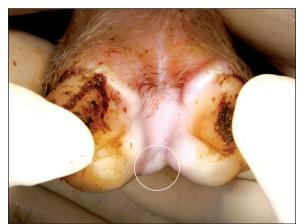

Vesicle in interdigital area.

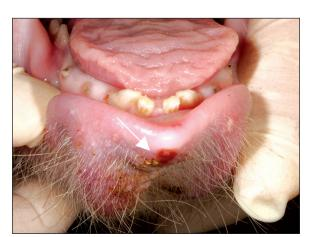

Erosion of tip of lower lip.

### DAY4

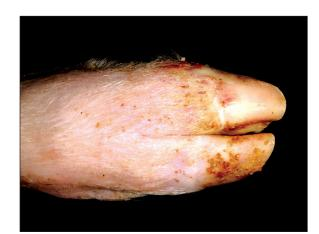

Blanched coronary band.

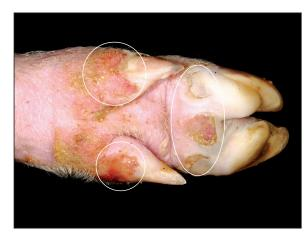

Ulcerations and erosions from ruptured vesicles.

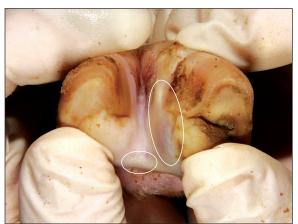

Vesicle in interdigital area and swollen coronary band.

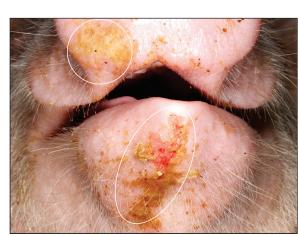

Erosion of lower lip and snout with fibrin.

### DAY 6

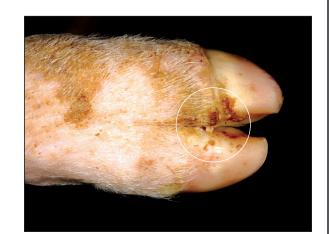

Necrosis of coronary band with crusting.

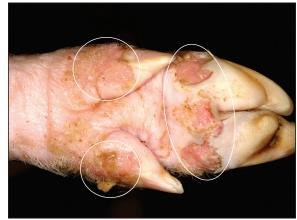

Multifocal deep ulcers, hoof pad and dewclaws at the coronary band.

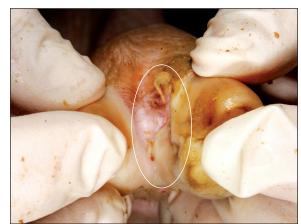

Interdigital ulceration at coronary band.

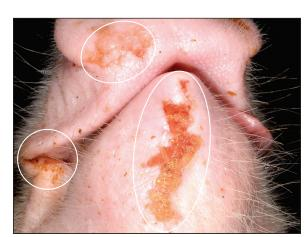

Ulcerative and erosive lesions of the skin on the lower jaw, lower snout, and unilateral commissure.

#### If you suspect a Foreign Animal Disease

Call your State Animal Health Official (SAHO) or Area Veterinarian-In-Charge (AVIC) to report your concerns. If you do not have access to the contact information of the SAHO or the AVIC at your location, you can call 1-866-536-7593, to reach the office of the AVIC for your state. You can also call the USDA APHIS Veterinary Services National Center for Animal Health Emergency Management at 800-940-6524 (24 hours) for assistance.

Photo Credit: USDA APHIS Foreign Animal Disease Diagnostic Laboratory and the Department of Homeland Security Visual Information Service at Plum Island Animal Disease Center



IOWA STATE UNIVERSITY®